

Using Luscent Anchors to Esthetically Restore and Reinforce Flared Root Canals



Howard E. Strassler, DMD, FADM, FAGD (hon.)

Professor and Director of Operative Dentistry Department of Restorative Dentistry University of Maryland Dental School Baltimore, Maryland

Private Practice
Pikesville, Maryland
Phone: 410.706.8476
Fax: 410.486.2363
Email:
hes001@dental.umaryland.edu



Richardo H. Marchiori, DDS

Professor of Clinical Dentistry Rio de Janeiro State University

Private Practice Petropolis, Rio de Janeiro, Brazil Phone: 011.55.242.313.000 Fax: 011.55.242.432.906

ndodontically-treated anterior, immature teeth with flared, oversized root canals present a daunting challenge to practitioners. These teeth have root canals with thin walls that are susceptible to fracture. Such large canals are also difficult to restore with posts, because a well-adapted cast post and cores lead to shadowing and graying of the root surfaces, which, in turn, leads to discoloration at the tooth's gingival margin.^{2,3} Only recently has an esthetic, translucent, bondable, fiberreinforced post system—Luscent Anchor (Dentatus USA)—become available (Figure 1).^{4,5} These bondable posts have been demonstrated to reinforce thin-walled roots through resin bonding internal root splinting.^{6,7}

When choosing an esthetic post system, there are a number of criteria the post must meet to guarantee clinical success. These include:

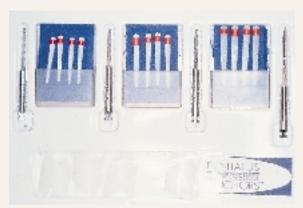

Figure 1—Light-transmitting, fiber-reinforced resin Luscent Anchor System.

Figure 3— Radiograph of thin-walled, flared root canal.

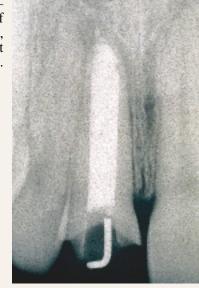

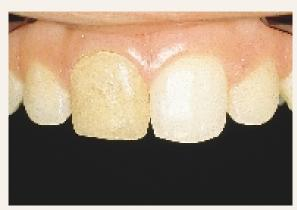

Figure 2—Acrylic resin temporary crown on maxillary central incisor.

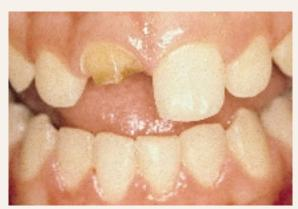

Figure 4—View with temporary crown removed. Note that at least one quarter of the crown remains.

- 1. Light transmission, which eliminates shadowing of the post within the tooth, maximizing the esthetics of the final restoration.
- 2. The ability to bond with the root canal for root reinforcement.
- 3. Impact absorption and dissipation, should the coronal portion of the tooth crown experience trauma.
- 4. Availability in multiple sizes, to fit different root canal diameters.

CASE REPORT

A 12-year-old boy presented, having fallen 30 days earlier and fractured his maxillary right central incisor. The patient had seen another dentist, who treated the tooth with endodontic therapy and a temporary acrylic resin crown (Figure 2). A radiograph revealed that the majority of the coronal tooth structure was missing and the root canal was thin-walled (Figure 3). It appeared that the tooth had been

86-87 March 2001 Contemporary Esthetics and Restorative Practice

Quick Tips continued

Figure 5—The gutta percha removal from the root canal is verified with a radiograph.

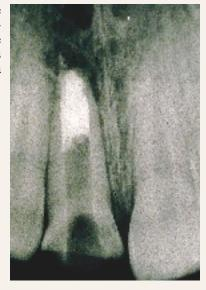

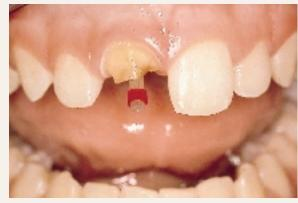

Figure 6a—The Luscent anchor is tried-in; facial view

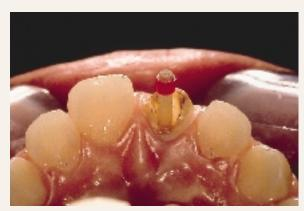

Figure 6b—The Luscent anchor is tried-in; lingual view

Figure 7—
Resin adhesive is painted on the Luscent Anchor.





Figure 8—Post cemented in root canal and light-cured.

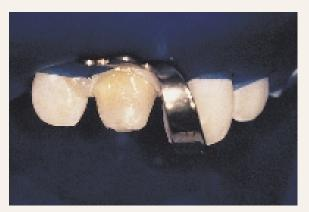

Figure 9—Composite resin core placed.

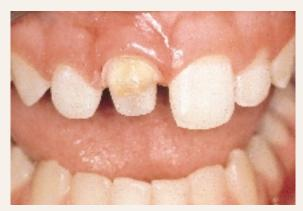

Figure 10—Completed crown preparation.

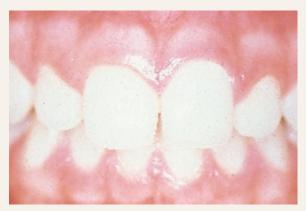

Figure 11—Cemented In-Ceram Spinell crown.

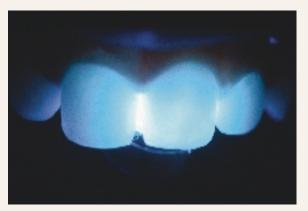

Figure 12—Translucency of all-ceramic crown with translucent Luscent Anchor visible transillumination.

nonvital before the recent accident, because of the large, flared root canal that was present. After a thorough clinical examination, it was determined that at least one quarter of the coronal tooth structure remained, and it could be restored with a bonded post and core and esthetic bonded crown to maximize tooth reinforcement.

The temporary crown was removed (Figure 4) and the gutta percha endodontic filling removed with reamers. A radiograph was made to verify the removal of the gutta percha and to assess whether the walls of the canal were clean and ready for the bonding procedure (Figure 5). The Luscent Anchor with the largest diameter, at 1.8 mm, was tried-in to verify placement within the root canal (Figures 6a and 6b). The root canal was etched for 15 seconds with a 35% phosphoric acid etching gel, and rinsed with water using an endodontic irrigation syringe. The canal was then dried

with paper points. The light-cure adhesive (One Step, Bisco) was painted with several coats in the root canal, using a microapplication brush. The Luscent Anchor was then coated with the same bonding resin (Figure 7). A hybrid composite resin (Charisma®, Heraeus Kulzer, Inc.) was placed into the root canal. The post was inserted into the root canal and light-cured for 2 minutes (Figure 8). The light-cured composite resin core (Charisma®) was then

placed (Figure 9).

Next, the central incisor was prepared with the final crown preparation (Figure 10). An impression was made and sent to the dental laboratory for fabrication of an all-ceramic crown. The all-ceramic crown (In-Ceram Spinell, Vita) was cemented using an adhesive resin technique (Figure 11). Note the esthetic translucency afforded by the Luscent Anchor when the ceramic crown is transilluminated (Figure 12). There is no

88 March 2001 Contemporary Esthetics and Restorative Practice

Quick Tips continued

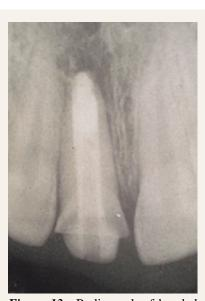

Figure 13—Radiograph of bonded Luscent Anchor within the root canal

evidence of the shadowing that is typically seen with metal and opaque white posts. The final radiograph demonstrates the bonded resin reinforcement afforded by placement of the Luscent Anchor (Figure 13).

CONCLUSION

The innovative Luscent Anchor system is an esthetic post that is matched for the current generation of esthetic crown materials because of its translucency. Unlike other esthetic prefabricated posts that recommend specific adhesives and resins, the Luscent Anchor allows practitioners to choose the adhesives and composite resins they have previously used with success.

ACKNOWLEDGMENTS

The author would like to thank Rolf Ankli, or Belo Horizonte, Minas Gerais, Brazil, for his artistic excellence in the fabrication of the In-Ceram Spinell crown for this patient.

REFERENCES

- Katebzadeh N, Dalton BC, Trope M: Strengthening immature teeth during and after apexification. J Endod 24(4): 256-259, 1998.
- 2. Robbins JW: Guidelines for the restoration of endodontically treated teeth. J Am Dent Assoc 120(5):558-562, 1990.
- 3. Takeda T, Ishigami K, Shimada A, et al: A study of discoloration of the gingiva by artificial crowns. Int J Prosthodont 9(2):197-202, 1996.
- 4. Strassler HE: Restoring endodontically

- compromised teeth with fiber-reinforced light transmitting anchors. Contemporary Esthetics and Restorative Practice 3(3): 58-60, 1999.
- 5. Strassler HE, Simon R, Hiatt H, et al: Using an esthetic post to restore and reinforce a maxillary incisor. Contemporary
- Esthetics and Restorative Practice 4(2): 36-44, 2000.
- Glassman G, Serota K, Soll J: A new method for the restoration of the endodontically treated tooth: the Luscent Anchor system. Oral Health 6(12):23-26, 1999.
- . Saupe WA, Gluskin AH, Radhi RA Jr.: A comparative study of fracture resistance between morphological dowel and cores and a resin-reinforced dowel system in the intraradicular restoration of structurally compromised roots. Quintessence Int 27(7):483-491, 1996.

CONTEMPORARY ESTHETICS AND RESTORATIVE PRACTICE

MARCH 2001

89